

ACADEMIC SOCIETY  
OF FAMILY MEDICINE



ROMANIAN JOURNAL OF

# MEDICAL PRACTICE



Vol. 19 No.3 (100) Year 2024

[www.samf.ro](http://www.samf.ro)

PRACTICA MEDICALĂ

*Peer Reviewed Journal*

## ORIGINAL ARTICLES

Immunohistochemical expression of netosis markers (MPO, H2A, H2B) in placenta of RPL women in Basrah Province

Urinary tract infection pathogens diagnosed in Basra city hospitals

A potential marker for increased LDL and hypertriglyceridemia risk

## CLINICAL STUDIES

Seroconversion Toxoplasmosis as a predictor for gestational diabetes mellitus among pregnant ladies in Iraq

Comparative evaluation of serum apelin, visfatin, and lipid levels in overweight hypertensive patients on enalapril versus telmisartan therapy

Clinical utility of NT-pro BNP in patients with acute cardiac failure: an observational study

Assessment of clinical and pathological response to neoadjuvant chemotherapy in breast cancer according to molecular subtypes

Study of immunological parameters associated with asthma with and without bacterial infection in Thi-Qar Province

Evaluating the coagulation parameters in acute ischemic versus hemorrhagic stroke patients upon hospital admission

Clinical assessment of female sexual hormones and some antioxidant vitamins in Iraqi women with polycystic ovary syndrome according to body mass index and blood group variables

## CASE REPORTS

Paraneoplastic motor neuron disease in a patient with sigmoid colon adenocarcinoma - a case report

Revision hip replacement by minimally invasive technique with anterior approach: three case study

Inflammatory synergy: a rare encounter of eosinophilic esophagitis and acute gastritis

Malignancy and tuberculosis coexistence: a case series study

## REVIEWS

"The silent killer": a case series on pulmonary embolisms

Paraneoplastic dermatoses

<https://RJMP.com.ro>

ISSN 1842-8258  
e-ISSN 2069-6108  
ISSN-L 1842-8258



9 771 842 825 007



  
AMALTEA

Academic Society of Family Medicine  
Societatea Academică de Medicină a Familiei



## ROMANIAN JOURNAL OF MEDICAL PRACTICE PRACTICA MEDICALĂ *Peer Reviewed Journal*

ISSN 1842-8258 | e-ISSN 2069-6108 | ISSN-L 1842-8258

DOI: 10.37897/RJMP

CNCSIS/CNCS Code 786 | Category B+

Official Website: <https://RJMP.com.ro>

*Romanian Journal of Medical Practice* is included in the *Medical Journals Directory of the Romanian College of Physicians* and is accredited as follows: annual subscription – 10 CME credits; authors of article – 80 CME credits.

### EDITORIAL BOARD

#### Editor-in-Chief

Acad. A.V. CIUREA

*Carol Davila University of Medicine and Pharmacy, Bucharest, Romania*

#### Founding Editor

† Acad. Adrian RESTIAN

*Carol Davila University of Medicine and Pharmacy, Bucharest, Romania*

#### Honorary Editors-in-Chief

Prof. Viorel JINGA, MD, PhD

*Carol Davila University of Medicine and Pharmacy, Bucharest, Romania*

Acad. Sorin RIGA

*Carol Davila University of Medicine and Pharmacy, Bucharest, Romania*

#### Deputy Editor-in-Chief

Prof. Dumitru MATEI, MD, PhD

*Carol Davila University of Medicine and Pharmacy, Bucharest, Romania*

*President of the Academic Society of Family Medicine*

#### Coordinating Editors

Assoc. Prof. Elena Adorata COMAN, MD, PhD

*Grigore T. Popa University of Medicine and Pharmacy, Iasi, Romania*

Lecturer Laura CONDUR, MD, PhD

*Ovidius University, Constanta, Romania*

Prof. Roxana FOLESCU, MD, PhD

*Victor Babes University of Medicine and Pharmacy, Timisoara, Romania*

**Assoc. Prof. Adela IANCU, MD, PhD**

*Carol Davila University of Medicine and Pharmacy, Bucharest, Romania*

**Assoc. Prof. Constantin KAMAL, MD, PhD**

*University of Medicine and Pharmacy, Craiova, Romania*

**Prof. Liana Mioara MOS, MD, PhD**

*Vasile Goldis University, Arad, Romania*

**Assoc. Prof. Andrea Elena NECULAU, MD, PhD**

*Transilvania University, Brasov, Romania*

**Lecturer Voica POP, MD, PhD**

*University of Oradea, Romania*

**Lecturer Aida PUIA, MD, PhD**

*Iuliu Hatieganu University of Medicine and Pharmacy, Cluj Napoca, Romania*

**Assoc. Prof. Ana Maria Alexandra STANESCU, MD, PhD**

*Carol Davila University of Medicine and Pharmacy, Bucharest, Romania*

**Assoc. Prof. Andreea VARGA, MD, PhD**

*University of Medicine and Pharmacy, Science and Technics, Tg. Mures, Romania*

**Prof. Carina VOINESCU, MD, PhD**

*Dunarea de Jos University, Galati, Romania*

#### **Associate Editors**

**Assoc. Prof. Radost ASSENOVA, MD, PhD**

*Medical University of Plovdiv, Bulgaria*

**Prof. Sancar BAYAR, MD, PhD**

*Ankara University School of Medicine, Turkey*

**Prof. Sc. Biserka BERGMAN-MARKOVIĆ, MD, PhD**

*Croatian Academy of Medical Sciences, Zagreb, Croatia*

**Prof. Oleksiy KORZH, MD, PhD**

*Kharkiv Medical Academy, Ukraine*

**Prof. Leonas VALIUS, MD, PhD**

*Lithuanian University of Health Sciences, Kaunas, Lithuania*

#### **Honorary Editors**

**Prof. Elena ARDELEANU, MD, PhD**

*Victor Babes University of Medicine and Pharmacy, Timisoara, Romania*

**Assoc. Prof. Luminita BELDEAN, MD, PhD**

*Lucian Blaga University, Sibiu, Romania*

**Prof. Viorela ENACHESCU, MD, PhD**

*University of Medicine and Pharmacy, Craiova, Romania*

**Prof. Eugeniu ILICEA, MD, PhD**

*Ovidius University, Constanta, Romania*

**Prof. Afilon JOMPAN, MD, PhD**

*Vasile Goldis University, Arad, Romania*

**Assoc. Prof. Razvan SUSAN, MD, PhD**

*Victor Babes University of Medicine and Pharmacy, Timisoara, Romania*

**Prof. Ioan TILEA, MD, PhD**

*University of Medicine and Pharmacy, Science and Technics, Tg. Mures, Romania*

### **Senior Editors**

**Prof. Viorel ALEXANDRESCU, MD, PhD**

*Titu Maiorescu University of Medicine and Pharmacy, Bucharest, Romania*

**Prof. Corin BADIU, MD, PhD**

*Carol Davila University of Medicine and Pharmacy, Bucharest, Romania*

**Assoc. Prof. Adrian COSTACHE, MD, PhD**

*Carol Davila University of Medicine and Pharmacy, Bucharest, Romania*

**Prof. Adrian GEORGESCU, MD, PhD**

*Carol Davila University of Medicine and Pharmacy, Bucharest, Romania*

### **Managing Editor**

**Mihai-Cristian POPESCU, MD**

*Bucharest, Romania*



## EDITORIAL COUNCIL

Prof. Viorel ALEXANDRESCU, MD, PhD	Titu Maiorescu University of Medicine and Pharmacy, Bucharest, Romania (Epidemiology)
Prof. Ion ANGHEL, MD, PhD	Carol Davila University of Medicine and Pharmacy, Bucharest, Romania (ENT)
Prof. Victoria ARAMA, MD, PhD	Carol Davila University of Medicine and Pharmacy, Bucharest, Romania (Infectious diseases)
Prof. Corin BADIU, MD, PhD	Carol Davila University of Medicine and Pharmacy, Bucharest, Romania (Endocrinology)
Lecturer Alice BALACEANU, MD, PhD	Carol Davila University of Medicine and Pharmacy, Bucharest, Romania (Internal medicine, Cardiology)
Dorin BEGHER, MD	Private Medical Office, Arad, Romania (Family medicine)
Lecturer Cristian Gabriel BEJAN, MD, PhD	Carol Davila University of Medicine and Pharmacy, Bucharest, Romania (Family medicine)
† Prof. Eugen CIOFU, MD, PhD	Carol Davila University of Medicine and Pharmacy, Bucharest, Romania (Pediatrics)
Acad. A.V. CIUREA	Carol Davila University of Medicine and Pharmacy, Bucharest, Romania (Neurology)
Assoc. Prof. Elena Adorata COMAN, MD, PhD	Grigore T. Popa University of Medicine and Pharmacy, Iasi, Romania (Family medicine)
Lecturer Laura CONDUR, MD, PhD	Ovidius University, Constanta, Romania (Family medicine)
Assoc. Prof. Adrian COSTACHE, MD, PhD	Carol Davila University of Medicine and Pharmacy, Bucharest, Romania (Ultrasonography)
Assoc. Prof. Floarea DAMASCHIN, MD, PhD	Constanta, Romania (Hygiene and ecology)
Prof. Mircea DICULESCU, MD, PhD	Carol Davila University of Medicine and Pharmacy, Bucharest, Romania (Hepatogastroenterology)
Vlad DIMA, MD, PhD	Filantropia Clinical Hospital, Bucharest, Romania (Neonatology)
Prof. Constantin DUMITRU DULCAN, MD, PhD	Carol Davila University of Medicine and Pharmacy, Bucharest, Romania (Neurology)
Prof. Roxana FOLESCU, MD, PhD	Victor Babes University of Medicine and Pharmacy, Timisoara, Romania (Family medicine)
Prof. Adrian GEORGESCU, MD, PhD	Carol Davila University of Medicine and Pharmacy, Bucharest, Romania (Pediatrics)
Prof. Ioan GHERGHINA, MD, PhD	Carol Davila University of Medicine and Pharmacy, Bucharest, Romania (Pediatrics, Immunology)
Lecturer Liviu GHILENCEA, MD, PhD	Carol Davila University of Medicine and Pharmacy, Bucharest, Romania (Family medicine, Cardiology)
Lecturer Ioana GRAJDEANU, MD, PhD	Carol Davila University of Medicine and Pharmacy, Bucharest, Romania (Family medicine)

Assoc. Prof. Adela Mihaela IANCU, MD, PhD	Carol Davila University of Medicine and Pharmacy, Bucharest, Romania (Family medicine)
Acad. Constantin IONESCU-TIRGOVISTE	Carol Davila University of Medicine and Pharmacy, Bucharest, Romania (Diabetes, nutrition, Metabolism)
Prof. Nicolae IORDACHE, MD, PhD	Carol Davila University of Medicine and Pharmacy, Bucharest, Romania (Surgery)
Assoc. Prof. Constantin KAMAL, MD, PhD	University of Medicine and Pharmacy, Craiova, Romania (Family medicine)
Assoc. Prof. Polliana LERU, MD, PhD	Carol Davila University of Medicine and Pharmacy, Bucharest, Romania (Internal medicine, Alergology, Clinical immunology, Family medicine)
Lecturer Mircea LUPUSORU, MD, PhD	Carol Davila University of Medicine and Pharmacy, Bucharest, Romania (Family medicine, Physiology)
Assoc. Prof. Mircea MANUC, MD, PhD	Carol Davila University of Medicine and Pharmacy, Bucharest, Romania (Gastroenterology)
Prof. Constantin MARICA, MD, PhD	Carol Davila University of Medicine and Pharmacy, Bucharest, Romania (Pneumophtisiology)
Andrei MARINESCU, MD	Bagdasar-Arseni Emergency Hospital, Bucharest, Romania (Neurology)
Assist. Prof. Alexandru MATEI, MD, PhD	Carol Davila University of Medicine and Pharmacy, Bucharest, Romania (Obstetrics-gynecology)
Prof. Liana Mioara MOS, MD, PhD	Vasile Goldis University, Arad, Romania (Family medicine)
Prof. Dimitrie NANU, MD, PhD	Carol Davila University of Medicine and Pharmacy, Bucharest, Romania (Obstetrics-gynecology)
Assoc. Prof. Andrea Elena NECULAU, MD, PhD	Transilvania University, Brasov, Romania (Family medicine)
Prof. Adriana Sarah NICA, MD, PhD	Carol Davila University of Medicine and Pharmacy, Bucharest, Romania (Medical rehabilitation)
Assoc. Prof. Vanda Roxana NIMIGEAN, MD, PhD	Carol Davila University of Medicine and Pharmacy, Bucharest, Romania (Stomatology)
Assoc. Prof. Viorel N. PARVULESCU, MD, PhD	University of Medicine and Pharmacy, Craiova, Romania (Family medicine)
Prof. Catalina POIANA, MD, PhD	Carol Davila University of Medicine and Pharmacy, Bucharest, Romania (Endocrinology)
Lecturer Voica POP, MD, PhD	University of Oradea, Romania (Family medicine)
Lecturer Aida PUIA, MD, PhD	Iuliu Hatieganu University of Medicine and Pharmacy, Cluj Napoca, Romania (Family medicine)
Acad. Sorin RIGA	Carol Davila University of Medicine and Pharmacy, Bucharest, Romania (Stressology, Adaptology, Mental health)
Assoc. Prof. Ana Maria Alexandra STANESCU, MD, PhD	Carol Davila University of Medicine and Pharmacy, Bucharest, Romania (Dermatology)
Assoc. Prof. Marilena STOIAN, MD, PhD	Carol Davila University of Medicine and Pharmacy, Bucharest, Romania (Internal Medicine, Nephrology)

Assoc. Prof. Andreea VARGA, MD, PhD	University of Medicine and Pharmacy, Science and Technics, Tg. Mures, Romania (Family medicine)
Prof. Carina VOINESCU, MD, PhD	Dunarea de Jos University, Galati, Romania (Family medicine)

## INTERNATIONAL COUNCIL

Assoc. Prof. Radost ASSENOVA, MD, PhD	Medical University of Plovdiv, Bulgaria (Urology)
Prof. Sancar BAYAR, MD, PhD	Ankara University School of Medicine, Turkey (Surgery, Oncological surgery)
Prof. Sc. Biserka BERGMAN-MARKOVIĆ, MD, PhD	Croatian Academy of Medical Sciences, Zagreb, Croatia (Family medicine)
Prof. Xheladin DRAÇINI, MD, PhD	University of Medicine, Tirana, Albania (Surgery)
Astrit M. GASHI, MD	University Clinical Center of Kosovo, Pristina, Kosovo (Obstetrics-gynecology)
Assoc. Prof. Jean-Pierre JACQUET, MD, PhD	Université Grenoble Alpes, France (Family medicine)
Prof. Oleksiy KORZH, MD, PhD	Kharkiv Medical Academy, Ukraine (Family medicine)
Prof. Serdar ÖZTORA, MD, PhD	Trakya University Faculty of Medicine, Turkey (Family medicine)
Prof. Leonas VALIUS, MD, PhD	Lithuanian University of Health Sciences, Kaunas, Lithuania (Family medicine)

**ORIGINAL ARTICLES****Immunohistochemical expression of netosis markers (MPO, H2A, H2B) in placenta of RPL women in Basrah Province***Sally Sh. Abed, Wafaa S. Shani, Dhamya S. Alharoon**[ full article ] — Ref: Ro J Med Pract. 2024;19(3). DOI: 10.37897/RJMP.2024.3.4 — « cite »***Urinary tract infection pathogens diagnosed in Basra city hospitals***Suaad A. Lafta, Alaa H. Abed, Maysoun K. Ibrahim**[ full article ] — Ref: Ro J Med Pract. 2024;19(3). DOI: 10.37897/RJMP.2024.3.5 — « cite »***A potential marker for increased LDL and hypertriglyceridemia risk***K.I.S.N. Vaishnavi, I. Mariraj, N. Krishna Geetha, Fahad Mohammedamin, A. Gowri Shankar**[ full article ] — Ref: Ro J Med Pract. 2024;19(3). DOI: 10.37897/RJMP.2024.3.6 — « cite »***CLINICAL STUDIES****Seroconversion Toxoplasmosis as a predictor for gestational diabetes mellitus among pregnant ladies in Iraq***Zainab A. Abd Alredha, Dawood S. Mahdi, Mahmood Th. Altemimi**[ full article ] — Ref: Ro J Med Pract. 2024;19(3). DOI: 10.37897/RJMP.2024.3.1 — « cite »***Comparative evaluation of serum apelin, visfatin, and lipid levels in overweight hypertensive patients on enalapril versus telmisartan therapy***Mina Khalid Mohammed, Ahmed Moyed Hussein, Jehan Abdulwahab Mohammad, Zainab Haitham Fathi**[ full article ] — Ref: Ro J Med Pract. 2024;19(3). DOI: 10.37897/RJMP.2024.3.2 — « cite »***Clinical utility of NT-pro BNP in patients with acute cardiac failure: an observational study***Devipriya Surapaneni, N. Bhubaneshwar, Dasi Sharath Chandra**[ full article ] — Ref: Ro J Med Pract. 2024;19(3). DOI: 10.37897/RJMP.2024.3.7 — « cite »***Assessment of clinical and pathological response to neoadjuvant chemotherapy in breast cancer according to molecular subtypes***Rabab Mohammed Ali Hasan\*, Manwar Abdulelah Al-Naqqash**[ full article ] — Ref: Ro J Med Pract. 2024;19(3). DOI: 10.37897/RJMP.2024.3.8 — « cite »***Study of immunological parameters associated with asthma with and without bacterial infection in Thi-Qar Province***Huda Kareem Abbas, Talib Hasan Ali**[ full article ] — Ref: Ro J Med Pract. 2024;19(3). DOI: 10.37897/RJMP.2024.3.9 — « cite »***Evaluating the coagulation parameters in acute ischemic versus hemorrhagic stroke patients upon hospital admission***Keesari Sai Sandeep Reddy, Priyadarshini Varadaraj, Subbaiah Senthilnathan, Vivekanandan T, Gunasekaran N**[ full article ] — Ref: Ro J Med Pract. 2024;19(3). DOI: 10.37897/RJMP.2024.3.10 — « cite »***Clinical assessment of female sexual hormones and some antioxidant vitamins in Iraqi women with polycystic ovary syndrome according to body mass index and blood group variables***Ashwaq A. Shenta, Abbas D.M. Al-Maliki**[ full article ] — Ref: Ro J Med Pract. 2024;19(3). DOI: 10.37897/RJMP.2024.3.11 — « cite »***CASE REPORTS****Paraneoplastic motor neuron disease in a patient with sigmoid colon adenocarcinoma - a case report***Keesari Sai Sandeep Reddy, Subbaiah Senthilnathan, Vivekanandan T, Priyadarshini Varadaraj, Gunasekaran N**[ full article ] — Ref: Ro J Med Pract. 2024;19(3). DOI: 10.37897/RJMP.2024.3.12 — « cite »***Revision hip replacement by minimally invasive technique with anterior approach: three case study***Truong Phu Ho-Man, Thanh Long Nguyen**[ full article ] — Ref: Ro J Med Pract. 2024;19(3). DOI: 10.37897/RJMP.2024.3.13 — « cite »***Inflammatory synergy: a rare encounter of eosinophilic esophagitis and acute gastritis***Priyadarshini V, K.I.S.N. Vaishnavi, N. Krishna Geetha, Gowri Shankar A**[ full article ] — Ref: Ro J Med Pract. 2024;19(3). DOI: 10.37897/RJMP.2024.3.14 — « cite »***Malignancy and tuberculosis coexistence: a case series study**



*Hind A Al-Hashemi, Abeer A Al-Mowali, Noor S Jummah, Sawsan S Al-Haroon, Jasim M Al-Diab*

[\[ full article \]](#) — Ref: *Ro J Med Pract.* 2024;19(3). DOI: 10.37897/RJMP.2024.3.15 — « cite »

## REVIEWS

### **“The silent killer”: a case series on pulmonary embolisms**

*Sharan Bose, P.K. Ananthakumar, K.V. Rajalakshmi, Jibin Simon*

[\[ full article \]](#) — Ref: *Ro J Med Pract.* 2024;19(3). DOI: 10.37897/RJMP.2024.3.3 — « cite »

### **Paraneoplastic dermatoses**

*Stephanie Natasha Djuanda, Willy Sandhika*

[\[ full article \]](#) — Ref: *Ro J Med Pract.* 2024;19(3). DOI: 10.37897/RJMP.2024.3.16 — « cite »

# Paraneoplastic dermatoses

Stephanie Natasha DJUANDA<sup>1</sup>, Willy SANDHIKA<sup>2</sup>

<sup>1</sup>Faculty of Medicine, University of Surabaya, Surabaya, East Java, Indonesia

<sup>2</sup>Faculty of Medicine, Airlangga University, Surabaya, East Java, Indonesia

## ABSTRACT

*The skin is a window to changes deep organ. Several skin lesions indicate a deep organ malignancy. An abrupt onset of multiple seborrheic keratosis indicates a deep organ malignancy, acanthosis nigricans can be a sign of malignancy at another organ. There is a form of pemphigus that occurs in corresponding to lymphoma or other neoplasm. Dermatomyositis is an autoimmune disease that involves skin and muscle, however it can be a sign to other organ malignancy. Sweet syndrome can indicate a myeloproliferative or lymphoproliferative disorder. Pyoderma gangrenosum can be a sign to other neoplastic disease. Understanding skin lesion would help us to seek and identify other organ malignancy in early stage.*

**Keywords:** neoplasm, paraneoplastic syndrome, malignancy, skin

## Abbreviations:

AN	– Acanthosis nigricans	SLE	– Systemic lupus erythematosus	MPDs	– myeloproliferative disorders
ANA	– Anti-nuclear antibody			LPDs	– lymphoproliferative disorders
DEJ	– Dermoepidermal junction	TEN	– Toxic epidermal necrosis	PG	– pyoderma gangrenosum
DM	– Dermatomyositis	Anti-dsDNA	– anti-double stranded deoxyribonucleic acid	IL	– interleukin
HE	– hematoxylin eosin	G-CSF	– Granulocyte-Colony stimulating factor	TNF	– Tumor necrosis factor
HIV	– Human Immunodeficiency virus	CKMB	– Creatinin Kinase-MB	PMN	– polymorphonuclear
MCP	– metacarpophalangeal	CPK	– Creatine Phosphokinase	IFN	– interferon
PCOS	– Polycystic ovary syndrome	LDH	– Lactate Dehydrogenase	AML	– acute myelogenous leukemia
PNP	– Paraneoplastic Pemphigus	SS	– Sweet syndrome	IBD	– inflammatory bowel disease
SJS	– Stevens-Johnson syndrome			MMP	– matrix metalloproteinase

## INTRODUCTION

Paraneoplastic syndrome is the symptoms of a malignant tumor, apart from the symptoms of the tumor itself. This is neither a symptom of a primary tumor nor a metastatic tumor. In general, symptoms of paraneoplastic syndrome arise because tumor cells actively produce certain hormones. However, some tumors that do not produce hormones can also cause symptoms of paraneoplastic syndrome.

The skin, as one of the outermost organs, can be a manifestation of paraneoplastic syndrome. There are several tumors in internal organs that may have an un-

clear presentation but give symptoms of paraneoplastic syndrome on the skin, known as paraneoplastic dermatoses.

## CONTENT

This article will discuss several paraneoplastic syndromes with skin manifestations.

### Seborrheic keratosis and Leser-Trélat sign

Seborrheic keratosis is a benign tumor on the skin that is common, especially in the elderly. These tumors

Corresponding author:

Willy Sandhika

E-mail: willysand@fk.unair.ac.id

Article History:

Received: 20 June 2024

Accepted: 17 September 2024



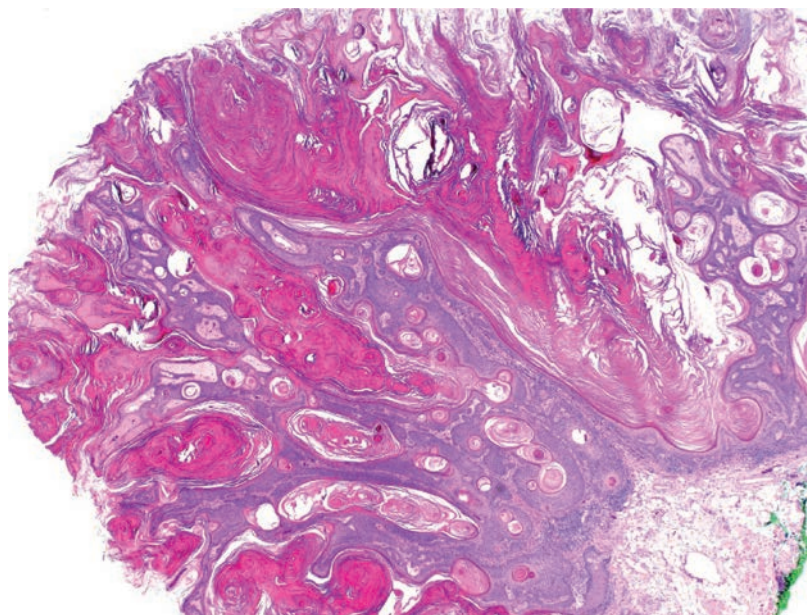

**FIGURE 1.** Histopathology feature of Leser Trélat sign. The microscopic feature are same as seborrheic keratosis, with hyperkeratosis, papillomatosis and pseudohorn cyst (HE, 100x) [9]

can sometimes present an asymmetric appearance similar to malignant melanoma. Microscopic examination can clearly differentiate seborrheic keratosis from malignant melanoma. In seborrheic keratosis, there are no signs of anaplasia [1].

Seborrheic keratoses are only a proliferation of mature squamous epithelial cells, which can be accompanied by the formation of excessive keratin material. This tumor is not a premalignant lesion. However, the presence of a lot of seborrheic keratosis can be a sign of malignancy in the internal organs, known as the Leser-Trélat sign. The neoplasm most often associated with Leser-Trélat sign is gastric adenocarcinoma [2], but apparently this sign is also found in other malignancies, namely lymphoproliferative disorders, lungs, bladder, breast and ovarian tumors [2-5].

However, it's important to note that Leser-Trélat sign is rare and does not always indicate the presence of cancer. Inamadar and Palit reported a case of Leser-Trélat sign, which occurred in a 32-year-old man with HIV infection. This patient experienced multiple eruptions of papules on the head, neck, and trunk within 3 weeks [6]. Hsu et al. reported the incidence of Leser-Trélat signs in post-heart transplant patients who were taking immunosuppressant drugs [7]. These two cases show that the immune system also plays a role in the occurrence of these signs. Therefore, it is very important for individuals who experience multiple seborrheic keratoses to undergo a thorough evaluation to determine the cause.

Histopathology examination of a biopsied seborrheic keratosis from a patient suspected to exhibit the Leser-Trélat sign does not show any significant difference compared to a seborrheic keratosis in a patient without underlying malignancy (Figure 1) [8,9].

### Acanthosis Nigricans (AN)

AN is a skin condition characterized by thickened, dark, velvety patches of skin, especially in intertriginous areas, such as the axilla and the neck. A generalized pruritus and mucosal involvement can be found [2,10]. While AN can be associated with certain malignancies, including deep organ malignancies, it is more commonly associated with non-cancerous conditions such as obesity, insulin resistance, hormonal disorders like PCOS, and certain medications [2].

In cases where AN is associated with malignancy, it often occurs in the context of adenocarcinomas, particularly gastric cancer or certain types of adenocarcinomas of the gastrointestinal tract. AN also can be found in other adenocarcinoma in diverse sites, include uterine, liver, intestine, pancreas, thyroid, ovary, kidney, breast, lung, bladder, prostate, and gallbladder [2,11].

Chu et al. reported paraneoplastic acanthosis nigricans appearing on the oral mucosa in a 59-year-old patient with endometrial carcinoma. This patient experienced papillomatous lesions that appeared in several parts of the body, especially on the lips, oral mucosa, and axilla. A skin biopsy examination of the lesions from the oral mucosa and axilla showed similar features [12].

It should be raised suspicion if the AN occur in sudden onset, in nonobese-patients and involved more widespread/ atypical area (interdigital, soles, palm, eyelids, perioral, or mucosal surfaces) [13]. Microscopically, skin biopsy would have feature of hyperkeratosis, papillomatosis, acanthosis, elongated dermal projections, or epidermal atrophy, and absence of inflammatory infiltrate (Figure 2).

It is important to note that AN is not specific to cancer and can occur in a variety of contexts. The presence



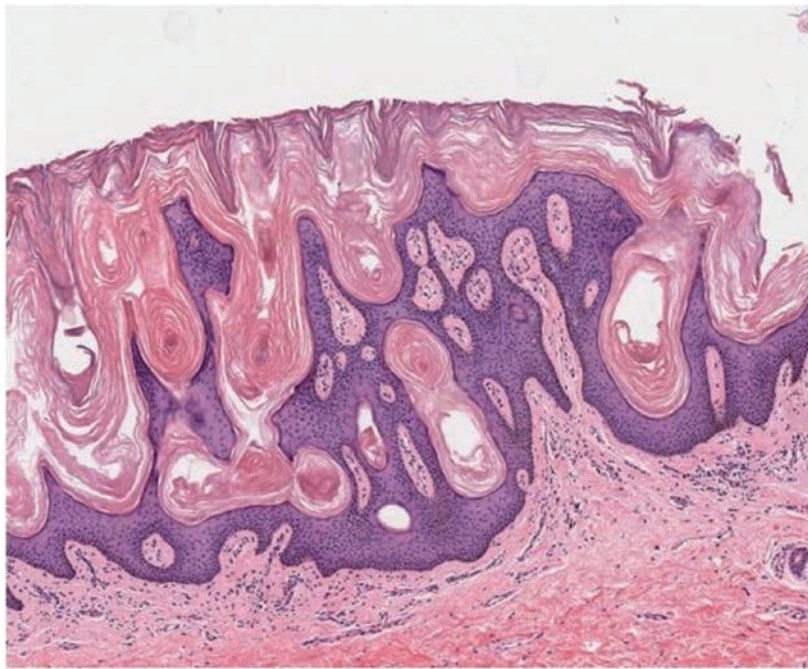

**FIGURE 2.** Histopathology feature of AN. A skin biopsy showing hyperkeratosis, papillomatosis, acanthosis, and increased dermal pigmentation in epidermis (HE, 200x) [12]

of AN may prompt further investigation to rule out underlying malignancy, especially if it presents suddenly, is extensive, or is associated with other signs that suggest a paraneoplastic syndrome.

### Paraneoplastic Pemphigus (PNP)

An autoimmune condition known as pemphigus causes a spectrum of blistering diseases called acantholysis, in which immunoglobulins attack keratinocyte cells and cause the epidermal cells to separate from one another. Although pemphigus vulgaris is the most common variety, malignancies may occasionally coexist with pemphigus. Among the scope of paraneoplastic syndromes, this condition is known as paraneoplastic pemphigus [14].

While PNP and pemphigus vulgaris typically affect the elderly, it has been discovered that PNP can also affect young people. PNP is most frequently linked to hematolymphoid cancers, including Castleman disease, chronic lymphocytic leukemia, and non-Hodgkin lymphoma. PNP in thymomas is likewise uncommon, but it does occur occasionally [14-15]. Castleman disease is typically the cause of PNP in children and adolescents [16].

Both pemphigus vulgaris and paraneoplastic pemphigus affect the skin and mucosa generally. The clinical symptoms of both vary but usually begin with lesions on the mucosa, (e.g oral mucosa, lips, conjunctiva, gastrointestinal and respiratory tract). Skin manifestation appears later and varies, from blistering to lichenoid lesion. Joy et al. reported a case of PNP in a 13-year-old teenager with erosion of the oral mucosa for 18 months

without any lesions on the skin or other mucosa. The patient was diagnosed with pemphigus vulgaris but did not respond to therapy and even worsened. Symptoms of stomatitis in PNP are generally more severe than in pemphigus vulgaris and do not respond to therapy. After a thorough examination, it was discovered that Castleman disease was present in the abdomen [17].

Before making a PNP diagnosis, Steven Johnson syndrome (SJS) and Toxic Epidermal Necrosis (TEN), must be ruled out. Despite having numerous similar features, SJS/TEN and PNP need to be distinguished from one another due to their very distinct management and prognosis. The treatment of PNP involves treating the main tumor, while in SJS/TEN requires discontinuing the causing drugs and giving steroids [15]. PNP has a mortality rate of up to 90% and a significantly less favorable outlook than SJS/TEN. Sepsis, gastrointestinal hemorrhage, and bronchitis obliterans are the complications that led to death [10,15].

It's yet unclear what causes PNP pathogenesis. Didona et al. state both humoral and cellular immunity has been shown to be involved in PNP. Cellular immunity is represented by T cells and Natural Killer Cells in the dermo-epidermal junction, and humoral immunity is represented by antibodies against adhesion molecules on the surface epithelium, such as plakins, plakophilin, and desmoglein [10].

Immunofluorescence, immunoprecipitation, and histological analysis are used to confirm the diagnosis of PNP. Histopathologically, PNP shows inflammatory cell infiltration and suprabasal acantholysis, which may be associated with epidermal necrosis (Figure 3A); in





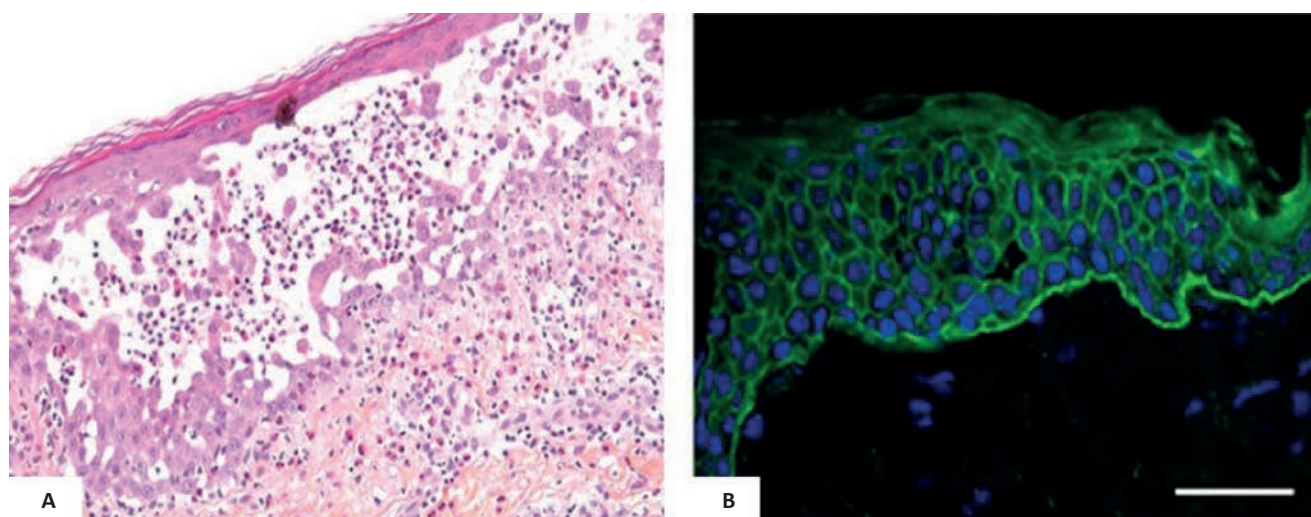

**FIGURE 3.** Histopathology and immunofluorescence feature of PNP. (A) Suprabasal acantholysis and intraepidermal blister formation with eosinophil and lymphocyte infiltrate (HE, 100x) [18]; (B) Direct immunofluorescence showed IgG deposit at intercellular spaces and dermoepidermal junction (IgG Immunofluorescence, 100x) [16]

contrast, SJS/TEN shows epidermal necrosis along with a normal stratum corneum. IgG deposits can be detected in the basement membrane and epidermal intercellular space by immunofluorescence analysis of PNP (Figure 3B). Finding protein complexes (plakin) in immunoprecipitation examination is the gold standard for diagnosing PNP [10,15,16,18].

### Paraneoplastic Dermatomyositis (DM)

Paraneoplastic DM is a rare autoimmune disease and is usually considered a diagnosis of exclusion. DM is an autoimmune inflammatory myopathy characterized by muscle weakness and skin rash. To be able to diagnose DM, the clinician needs to exclude other diseases such as psoriasis, lichen planus [19], seborrheic dermatitis, SLE, and drug eruption [20]. While it can occur on its own, it is considered a paraneoplastic syndrome when it is associated with an underlying malignancy. Patients with DM have an increased risk of developing certain types of cancer compared to the general population. In many cases, DM precedes the diagnosis of cancer, which suggests that it can be a paraneoplastic syndrome associated with an underlying malignancy. Some of the malignancies reported to be associated with DM are ovarian, lung, gastrointestinal, nasopharyngeal, breast, prostate, kidney, non-Hodgkin lymphoma, and even some cases of sarcoma [21]. For this reason, it is necessary to carry out a thorough history regarding the presence of additional symptoms, history of previous illnesses, medication history, family history, as well as factors that trigger and relieve the symptoms. In addition, physical and other supporting procedures, for example, muscle enzyme examination, electromyography, serological examination of anti ds-DNA, ANA, and skin and muscle biopsy [20].

Like other autoimmune diseases, DM is more common in women. Symptoms of DM generally begin with varying skin symptoms and last for several months to years before muscle involvement occurs. Clinician should suspect of DM if specific signs are found, especially Gottron's sign and Gottron's papule. Gottron's sign is the presence of erythematous macules on the extremities, especially on the dorsal and lateral areas of the fingers, knees, and elbows. Gottron papules are red-purple papules on prominent body surfaces, for example, the MCP area, interphalanges, and distal interphalangeal joints. These lesions can extend to the nail border [10,19].

This feature needs to be differentiated from lichen planus and psoriasis. Ricceri et al. reported a case of a 30-year-old woman with lesions in the form of reddish papules in the MCP area and interphalangeal joints. There was no increase in muscle enzymes or changes in electromyography, so the patient was diagnosed with psoriasis, but it did not improve with topical treatment [19].

Aside from periungual telangiectasis with dystrophic cuticles and local hemorrhagic infarction (Keining's sign), other skin symptoms associated with DM include symmetrical erythema in the face accompanied by edema (heliotrope rash), erythematous rash in the thoracic and back areas (shawl and V-sign), vasculitis, and calcinosis cutis. It is necessary to distinguish these symptoms from seborrheic dermatitis and SLE [10].

In addition to cutaneous complaints, DM also causes weakness in the muscles. Dysphagia, which may be accompanied by diaphragmatic weakness, and gradual symmetrical weakness in the proximal extremities are among the symptoms [22]. The outcomes of the follow-up examination, which revealed variations in the waves on the electromyography examination and an



increase in muscle enzyme levels (e.g CKMB, CPK, and LDH) are likely to confirm the presence of this weakness [10]. It was discovered that several autoantibodies against TIF1-Y and anti-NXP-229 were implicated in DM, and the presence of these antibodies further raised the risk of malignancy [23].

Merry et al. reported a case of DM in a 43-year-old female patient with metastatic leiomyosarcoma accompanied by symptoms of DM. The patient complained of a maculopapular rash on the face and chest area that extended to the extremities, accompanied by peri-orbital edema and weakness in both legs. Laboratory results showed a slight increase in leukocyte count, C-reactive protein, creatine kinase, alanine transaminase, and ANA test levels. The myositis antibody panel only showed positive results for TIF1-Y. A muscle biopsy was not performed to minimize the risk of metastasis [21].

Histopathological images from skin biopsies in patients with DM show thinning of the epidermis, hydropic degeneration of basal cells, edema in the papillary dermis accompanied by mononuclear inflammatory cell infiltrates, and mucin deposition in the dermis and DEJ layers (Figure 4) [24]. Skin biopsy examination with hematoxylin eosin makes it difficult to differentiate between DM and SLE. Histopathological examination of a muscle biopsy shows segmental necrosis of muscle fibers accompanied by loss of capillary blood vessels and infiltration of lymphocyte, histiocytes and plasma cells [10,20].

### Sweet syndrome (SS)

Sweet syndrome also known as acute febrile neutrophilic dermatosis, is a rare skin condition characterized by fever, painful skin lesions, and neutrophilic infiltration of the skin. While Sweet syndrome can be associated with malignancies, including deep organ malignancies, it is more commonly associated with various other conditions, such as infections, inflammatory diseases, medications, and autoimmune disorders [25]. When Sweet syndrome occurs in association with malignancy, it is termed “paraneoplastic Sweet syndrome.” The malignancies most commonly associated with paraneoplastic Sweet syndrome include hematologic malignancies (such as acute myeloid leukemia, myelodysplastic syndromes, and Hodgkin lymphoma as well as solid tumors like gastrointestinal, genitourinary, and respiratory tract cancers [2,26]. Gormley et al. reported Sweet syndrome in melanoma patient treated with ipilimumab [27].

Sweet syndrome can be associated with deep organ malignancies, but it is important to recognize that it can also occur in association with various other conditions. Further evaluation is necessary to determine the underlying cause in each individual case. There is a recognized association between Sweet syndrome and myeloproliferative disorders (MPDs). MPDs are a group of hematologic malignancies characterized by the abnormal proliferation of blood cells in the bone marrow. Examples of MPDs include polycythemia vera, essential thrombocythemia, and primary myelofibrosis. Sweet



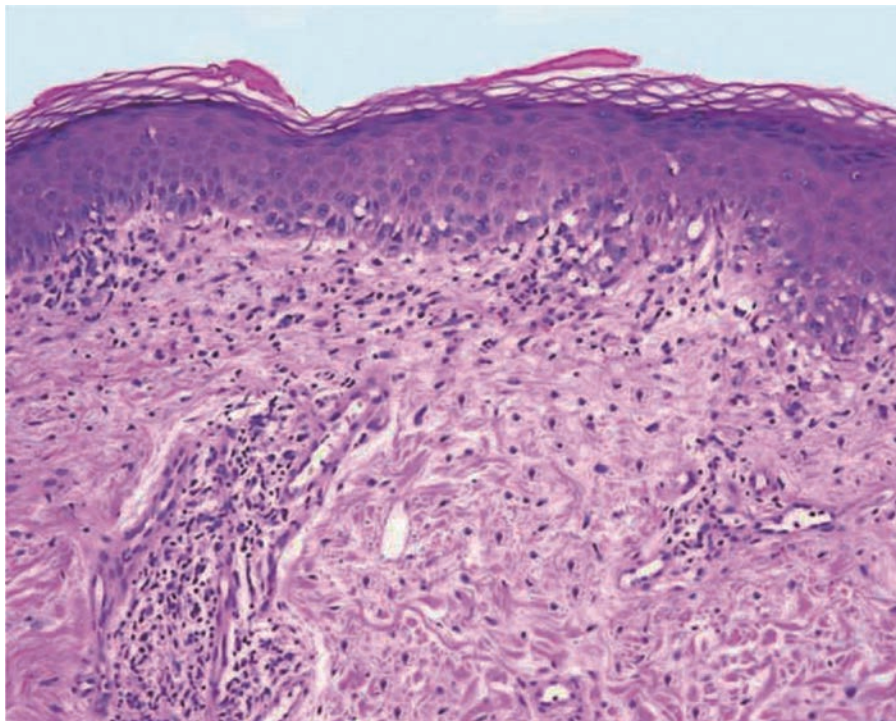

**FIGURE 4.** Histopathology feature of paraneoplastic DM. A skin biopsy from dermatomyositis patients showed thinning of the epidermis, hydropic degeneration of basal cells, edema in the papillary dermis accompanied by lymphocytes, histiocytes, plasma cells, and mucin deposition in the dermis (HE, 200x) [24]

syndrome can occur in individuals with myeloproliferative disorders, particularly in cases where there is an underlying inflammatory or immune dysregulation. In fact, Sweet syndrome is considered one of the dermatologic manifestations of myeloproliferative disorders. The exact mechanisms underlying the association between Sweet syndrome and myeloproliferative disorders are not fully understood, but it is believed to involve the release of pro-inflammatory cytokines and other inflammatory mediators from dysregulated immune cells and leukocytes in the bone marrow [26]. Heath and Ortega-Loayza showed that neutrophils in patients with Sweet syndrome had a lower apoptotic rate and higher survival ability, resulting in high G-CSF levels in these patients. This situation is exacerbated by tumor cells, which can also produce G-CSF [28].

When Sweet syndrome occurs in association with a myeloproliferative disorder, it is important for health-care providers to evaluate and manage both conditions simultaneously. Treatment may involve addressing the underlying MPD as well as providing symptomatic relief for Sweet syndrome skin lesions, often with corticosteroids or other immunosuppressive agents [29].

There is a recognized association between Sweet syndrome and lymphoproliferative disorders (LPDs). Lymphoproliferative disorders are a group of conditions characterized by the abnormal proliferation of lymphocytes, which are a type of white blood cell involved in the body's immune response. Examples of lymphoproliferative disorders include Hodgkin lymphoma, non-Hodgkin lymphoma, and lymphocytic leukemia [29].

If a histological study reveals neutrophil infiltrates in the skin lesion, SS can be diagnosed. These skin lesions can occur anywhere on the body, from the head to the toes, and can vary in size from painful plaques to pustules. Aside from that, peripheral leukocytosis, arthralgia, and fever also accompany the onset of these disorders. It can be challenging to distinguish this disease from necrotizing fasciitis in severe situations. In a case series of 54 patients, Sanchez et al. found that 51 percent of them had necrotizing fasciitis and were therefore not treated appropriately [30].

When Sweet syndrome is evaluated histopathologically, extensive neutrophil infiltrates can be observed in the reticular dermis along with blood vessel dilation and papillary dermal edema. The epidermis appears normal with mild spongiosis [27].

### **Pyoderma gangrenosum (PG)**

Pyoderma gangrenosum is a rare and progressive skin disease. Clinically, PG manifests as pustules - painful reddish vesicles that can coalesce quickly and cause ulceration and necrosis. PG is a chronic skin disease, and initially thought to be the result of an infectious process. However, debridement and antibiotics did not

seem to cure PG; on the contrary, they seemed to worsen the disease [10,31]. Therapy with steroids and immunosuppressant drugs actually gives better results; therefore, PG is considered to be more related to the process of autoimmunity, and neutrophils are thought to play an important role in the pathogenesis of this disease [31,32].

Until now, the pathogenesis of PG has been unclear. According to Gameiro et al., PG is most likely caused by an imbalance in neutrophil homeostasis. In PG and several other neutrophilic diseases (e.g., Sweet syndrome), there are increased levels of pro-inflammatory cytokines (IL-1 $\beta$ , IL-6, TNF- $\alpha$ , IFN- $\gamma$ ), and G-CSF in the blood and various organs, especially the skin. The presence of proinflammatory cytokines and various chemokines such as IL-8/CXCL8 and CXCL 1,2,3 will cause active recruitment and infiltration of T cells and neutrophils into the skin. Apart from that, Matrix metalloproteinase (MMP) expression was also found, which destroys the extracellular matrix and plays a role in producing neutrophilic chemokines. The increase in Elafin, a neutrophil elastase inhibitor expressed by damaged keratinocytes, plays a role in enhancing the process of tissue damage and apoptosis. This process contributes to ulcer formation, impaired remodeling, and the wound healing process in PG [31].

PG is generally a manifestation of several diseases, both neoplastic and non-neoplastic. While PG is frequently linked to rheumatoid arthritis, autoinflammatory disorders, and IBD, it can also occasionally be a sign of solid organ and hematological malignancy. Multiple reports in the literature have found an association between PG and solid organ tumors [33]. Hematolymphoid malignancies are more frequently associated with PG and usually take the form of AML.

In research by Shah et al., it was found that the solid organ malignancy most commonly associated with PG was breast cancer (31.6%), followed by carcinoma of the gastrointestinal tract (colorectal, gastric, ileum), respiratory tract (lung, hypopharynx), and renal carcinoma [32].

Histopathological examination of PG does not provide a specific picture. Microscopically, polymorphonuclear (PMN) infiltrates were only found in the dermis. In late-stage cases, it can be accompanied by mononuclear inflammatory cell infiltrates and fibrosis, as well as leukoclastic and lymphocyte-mediated vasculitis [10].

Because it is a rare case, to be able to diagnose PG as paraneoplastic dermatoses, other diseases and PG associated with other autoimmune diseases must be excluded. According to You et al. (2018), a PG is considered to be a paraneoplastic dermatosis if the lesion does not respond to immunosuppressive agents commonly used as PG therapy; the lesion disappears with-

out recurrence within 3 years after complete removal of the primary tumor [34].

## CONCLUSION

Several inflammatory dermatoses have been identified as paraneoplastic dermatoses. These dermatoses are an inflammatory condition that does not have any atypia nor malignant features; however, they can be a sign to other deep organ malignancy. There were no

differences between paraneoplastic dermatoses compare to non-paraneoplastic counterpart. Therefore, an abrupt onset of these conditions condition should raise a suspicious of paraneoplastic syndrome and a search must be done thoroughly to find whether there was any malignancy of other deep organs in the body.

*Conflict of interest:* none declared

*Financial support:* none declared

## REFERENCES

- Izikson L, Sober AJ, Mihm MC, Zembowicz A. Prevalence of melanoma clinically resembling seborrheic keratosis: analysis of 9204 cases. *Arch Dermatol.* 2002;138(12):1562-66. <https://doi.org/10.1001/archderm.138.12.1562>
- Da Silva JA, Mesquita KC, Igreja ACSM, Lucas ICRN, Freitas AF, Oliveira SM, et al. Paraneoplastic cutaneous manifestations: concepts and updates. *An Bras Dermatol.* 2013;88(1):9-22. <https://doi.org/10.1590/S0365-05962013000100001>
- Chavez MY, Perez PU. Cutaneous alerts in systemic malignancy: part I. *Actas Dermosifiliogr.* 2013;104(4):285-98. <https://doi.org/10.1016/j.adengl.2012.03.027>
- Tagami T, Alhalabi O, Ward N, Huang J. Paraneoplastic dermatosis in a patient with anaplastic large-cell lymphoma: case report and literature review. *Dermatopathology.* 2016;3:39-43. <https://doi.org/10.1159/000445766>
- Andre R, Laffitte E, Abosaleh M, Cortes B, Toutous-Trellu L, Kaya G. Sign of Leser-Trélat and cutaneous t-cell lymphoma: a rare association. *Dermatopathology.* 2018;5:69-73. <https://doi.org/10.1159/000488982>
- Inamadar AC, Palit A. Eruptive seborrheic keratosis in human immunodeficiency virus infection: a coincidence or 'the sign of Leser-Trélat'? *Br J Dermatol.* 2003;149:435-36. <https://doi.org/10.1046/j.1365-2133.2003.05463.x>
- Hsu C, Abraham S, Campanelli A, Saurat JH, Piquet V. Sign of Leser-Trélat in a heart transplant recipient. *Br J Dermatol.* 2005;153:861-62. <https://doi.org/10.1111/j.1365-2133.2005.06850.x>
- Bernett CN, Schmieder GJ. Leser-Trélat Sign. In: StatPearls [Internet]. 2022 [cited 2024 May]. Available from: <https://www.ncbi.nlm.nih.gov/books/NBK470554/>
- Underwood CIM, Boswell E. Seborrheic keratosis. PathologyOutlines.com website [Internet]. 2022 [cited April 30th, 2024]. Available from: <https://www.pathologyoutlines.com/topic/skintumornonmelanocyticsk.html>
- Didona D, Fania L, Didona B, Eming R, Hertl M, Di Zenzo G. Paraneoplastic dermatoses: a brief general review and an extensive analysis of paraneoplastic pemphigus and paraneoplastic dermatomyositis. *Int J Mol Sci.* 2020;21:2178; <https://doi.org/10.3390/ijms21062178>
- Kubicka-Wolkowska J, Debska-Scmich S, Lisik-Habib M, Noweta M, Potemski P. Malignant acanthosis nigricans associated with prostate cancer: a case report. *BMC Urol.* 2014;14(88);1-4. <https://doi.org/10.1186/1471-2490-14-88>
- Chu HW, Li JM, Chen GF, Ma JY. Oral malignant acanthosis nigricans associated with endometrial adenocarcinoma. *Int J Oral Sci.* 2014;6:247-9. <https://doi.org/10.1038/ijos.2014.1>
- Caccavale S, Brancaccio G, Agozzino M, Vitiello P, Alfano R, Argenziano G. Obligate and facultative paraneoplastic dermatoses: an overview. *Dermatol Pract Concept.* 2018;8(3):191-7. <https://doi.org/10.5826/dpc.0803a09>
- Porro AM, Caetano LVN, Maehara LSN, Enokihara MMS. Non-classical forms of pemphigus: pemphigus herpetiformis, IgA pemphigus, paraneoplastic pemphigus and IgG/IgA pemphigus. *An Bras Dermatol.* 2014;89(1):96-117. <https://doi.org/10.1590/abd1806-4841.20142459>
- McLarney RM, Valdes-Rodriguez RH, Isaza-Gonzalez G, Miller JH, Hsu S, Motaparthy K. Paraneoplastic pemphigus mimicking toxic epidermal necrolysis: an underdiagnosed entity? *JAAD Case Reports.* 2018;4:67-71. <https://doi.org/10.1016/j.jcdr.2017.11.002>
- Kim JH, Kim SC. Paraneoplastic pemphigus: paraneoplastic autoimmune disease of the skin and mucosa. *Front Immunol.* 2019;10:1259. <https://doi.org/10.3389/fimmu.2019.01259>
- Joy N, George AE, Skaria L. Paraneoplastic pemphigus associated with Castleman's disease in a 13-year-old boy. *J Skin Sex Trans Dis.* 2021;3(1):80-3. [https://doi.org/10.25259/JSSTD\\_22\\_2020](https://doi.org/10.25259/JSSTD_22_2020)
- Yatim A, Bohelay G, Grootenboer-Mignot S, Prost-Squarcioni C, Alexandre M, Le Roux-Willet C, et al. Paraneoplastic pemphigus revealed by anti programmed death-1 Pembrolizumab therapy for cutaneous squamous cell carcinoma complicating hidradenitis suppurativa. *Front Med.* 2019;6(249):1-7. <https://doi.org/10.3389/fmed.2019.00249>
- Ricceri F, Prignano F. Gottron papules: a pathognomonic sign of dermatomyositis. *CMAJ.* 2013;15(2):148. <https://doi.org/10.1503/cmaj.111791>
- Wolff K, Johnson RS. In: Fitzpatrick's Color Atlas, Synopsis of Clinical Dermatology. 6th ed. United States: McGraw-Hill Medical. 2009
- Merry E, Smrke A, Halai K, Patel G, Thway K, Jones RL. Paraneoplastic dermatomyositis associated with metastatic leiomyosarcoma of unknown primary. *Clin Sarcoma Res.* 2020;10(15):1-7. <https://doi.org/10.1186/s13569-020-00140-w>
- Ofori E, Ramai D, Ona M, Reddy M. Paraneoplastic Dermatomyositis syndrome presenting as dysphagia. *Gastroenterol Res.* 2017;10(4):251-4. <https://doi.org/10.14740/gr841w>
- Laidler NK. Dermatomyositis as a paraneoplastic phenomenon in oesophageal cancer. *BMJ Case Rep.* 2018;11:e227387. <https://doi.org/10.1136/bcr-2018-227387>
- Ferronato M, Lalane C, Quarnet C, Cevolani M, Ricci C, Granito A, et al. 2023. Paraneoplastic anti-Tif1-gamma autoantibody-positive dermatomyositis as clinical presentation of hepatocellular carcinoma recurrence. *J Clin Transl Hepatol.* 2023;11(1):253-9. <https://doi.org/10.14218/JCTH.2021.00573>
- Niyas-Vettakkara KM, Banerjee S, Mittal A, Goel P, Kumar P, Baitha U, et al. Not so sweet; severe Sweet's syndrome presenting as SIRS and pleural effusion. *J Family Med Prim Care.* 2018;7:1584-7. [https://doi.org/10.4103/jfmpc.jfmpc\\_289\\_18](https://doi.org/10.4103/jfmpc.jfmpc_289_18)
- Ferea CR, Mihai SN, Balan G, Badescu MC, Tutunaru D, Tatu AL. Sweet Syndrome associated with myelodysplastic syndrome – a review of a multidisciplinary approach. *Life.* 2023;13(809):1-16. <https://doi.org/10.3390/life13030809>
- Gormley R, Wanat K, Elenitsas R, Giles J, Mcgettigan S, Schuchter L, et al. Ipilimumab-associated Sweet syndrome in melanoma

- patient. *J Am Acad Dermatol*. 2014;71(5):e211-3. doi: <http://doi.org/10.1016/j.jaad.2014.06.042>
28. Heath MS, Ortega-Loayza AG. Insights into the pathogenesis of Sweet's Syndrome. *Front Immunol*. 2019;10:414. <https://doi.org/10.3389/fimmu.2019.00414>
29. Hashemi SM, Fazeli SA, Vahedi A, Golabchifard R. Rituximab for refractory subcutaneous Sweet's syndrome in chronic lymphocytic leukemia: A case report. *Mol Clin Oncol*. 2016;4(3):436-40. <https://doi.org/10.3892/mco.2015.715>
30. Sanchez IM, Lowenstein S, Johnson KA, Babik J, Haag C, Keller JJ, et al. Clinical features of neutrophilic dermatosis variants resembling necrotizing fasciitis. *JAMA Dermatol*. 2019;155(1):79-84. <https://doi.org/10.1001/jamadermatol.2018.3890>
31. Gameiro A, Pereira N, Cardoso JC, Gonçalo M. Pyoderma gangrenosum: challenges and solutions. *Clin Cosmet Investig Dermatol*. 2015;8:285-93. <https://doi.org/10.2147/CCID.S61202>
32. Shah M, Sachdeva M, Gefri A, Jfri A. Paraneoplastic pyoderma gangrenosum in solid organ malignancy: a literature review. *Int J Dermatol*. 2020;59(2):154-8. <https://doi.org/10.1111/ijd.14637>
33. Shahi V, Wetter DA. Pyoderma gangrenosum associated with solid organ malignancies. *Int J Dermatol*. 2015;54(9):e351-e357. <https://doi.org/10.1111/ijd.12796>
34. You HR, Ju JK, Yun SJ, Lee JB, Kim SJ, Won YH, et al. Paraneoplastic pyoderma gangrenosum associated with rectal adenocarcinoma. *Ann Dermatol*. 2018;30(1):79-82. <https://doi.org/10.5021/ad.2018.30.1.79>



# Source details

## Romanian Journal of Medical Practice

Open Access ⓘ

Years currently covered by Scopus: from 2019 to 2024

Publisher: Amaltea Medical Publishing House

ISSN: 1842-8258 E-ISSN: 2069-6108

Subject area: Medicine: General Medicine

Source type: Journal

CiteScore 2023

0.2 ⓘ

SJR 2023

0.105 ⓘ

SNIP 2023

0.022 ⓘ

[View all documents >](#)

[Set document alert](#)

[Save to source list](#)

[CiteScore](#) [CiteScore rank & trend](#) [Scopus content coverage](#)

CiteScore 2023 ▼

$$0.2 = \frac{50 \text{ Citations } 2020 - 2023}{315 \text{ Documents } 2020 - 2023}$$

Calculated on 05 May, 2024

CiteScoreTracker 2024 ⓘ

$$0.1 = \frac{40 \text{ Citations to date}}{276 \text{ Documents to date}}$$

Last updated on 05 October, 2024 • Updated monthly

### CiteScore rank 2023 ⓘ

Category	Rank	Percentile
Medicine		
General Medicine	#582/636	8th

[View CiteScore methodology >](#) [CiteScore FAQ >](#) [Add CiteScore to your site ↗](#)



---

## About Scopus

[What is Scopus](#)

[Content coverage](#)

[Scopus blog](#)

[Scopus API](#)

[Privacy matters](#)

## Language

[日本語版を表示する](#)

[查看简体中文版本](#)

[查看繁體中文版本](#)

[Просмотр версии на русском языке](#)

## Customer Service

[Help](#)

[Tutorials](#)

[Contact us](#)

---

## ELSEVIER

[Terms and conditions](#) [Privacy policy](#) [Cookies settings](#)

All content on this site: Copyright © 2024 Elsevier B.V. [↗](#), its licensors, and contributors. All rights are reserved, including those for text and data mining, AI training, and similar technologies. For all open access content, the Creative Commons licensing terms apply.

We use cookies to help provide and enhance our service and tailor content. By continuing, you agree to the use of cookies [↗](#).



# Submit Paper for Publication

IJFMR - Academic Journal

0

## Romanian Journal of Medical Practice

COUNTRY	SUBJECT AREA AND CATEGORY	PUBLISHER	H-INDEX
<p>Romania</p> <p> Universities and research institutions in Romania</p> <p> Media Ranking in Romania</p>	<p>Medicine</p> <p>└ Medicine (miscellaneous)</p>	<p>Amaltea Medical Publishing House</p>	<p>4</p>
PUBLICATION TYPE	ISSN	COVERAGE	INFORMATION
<p>Journals</p>	<p>18428258, 20696108</p>	<p>2021-2023</p>	<p><a href="#">Homepage</a></p> <p><a href="#">How to publish in this journal</a></p> <p><a href="mailto:editor@rjmr.com.ro">editor@rjmr.com.ro</a></p>



SCOPE

ROMANIAN JOURNAL OF MEDICAL PRACTICE – RJMP (Revista Practica Medicala) was founded in 1996 by Adrian Restian, and later (2006) developed to its modern form, as a joint project of Academic Society of Family Medicine and Romanian Academy of Medical Sciences. RJMP became a prestigious multidisciplinary scientific journal which publishes original papers, review articles, case reports and letters to the editor on various medical and surgical areas – up-to-date reviews and researches. RJMP provides a high quality in terms of scientific content, but also the editorial and graphic aspect, both through an impartial process of selection, evaluation and correction of articles (peer review procedure), as well as providing editorial, graphic and printing conditions at the highest level. In order to increase the scientific standards of the journal, special attention was paid to the improvement of the quality of the published materials, which included articles aimed at deepening the information on prevention and multidisciplinary health care, classified by sections: general papers, original articles, scientific research, clinical studies, case presentations. A team of reputable medical professionals is involved in a rigorous peer review process that complies with international ethics and quality requirements in the academic world. Increasing the visibility of the ROMANIAN JOURNAL OF MEDICAL PRACTICE is achieved not only through the exchange of articles with other publications and the collaboration with similar national and international bodies, but also through the dedicated website where the latest published articles are posted, offering the opportunity to be informed in real time

 Join the conversation about this journal

←


Ads by Google


Stop seeing this ad Why this ad? ⓘ

←

Ads by Google

Stop seeing this ad Why this ad? ⓘ

 Quartiles



FIND SIMILAR JOURNALS ?

<p>1 <b>Romanian Medical Journal</b></p> <p>ROU</p> <p><b>65%</b> similarity</p>	<p>2 <b>Gynakologische Praxis</b></p> <p>DEU</p> <p><b>55%</b> similarity</p>	<p>3 <b>Chinese Journal of Obstetrics and Gynecology and</b></p> <p>CHN</p> <p><b>53%</b> similarity</p>	<p>4 <b>Medicine (U</b></p> <p>USA</p> <p><b>5</b> si</p>
--	---	--	---





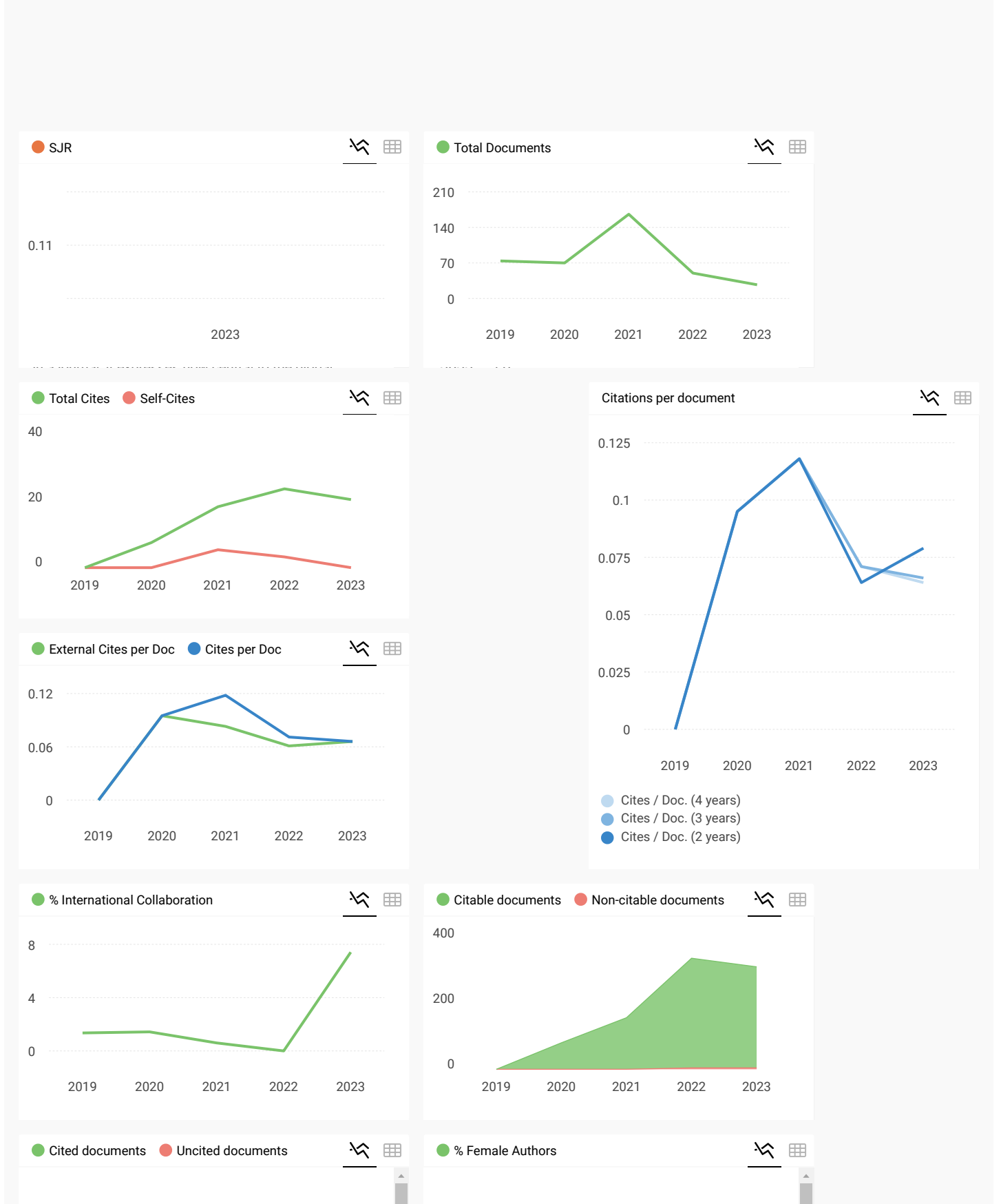

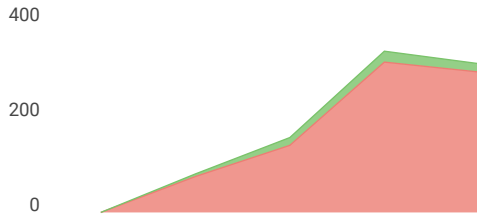

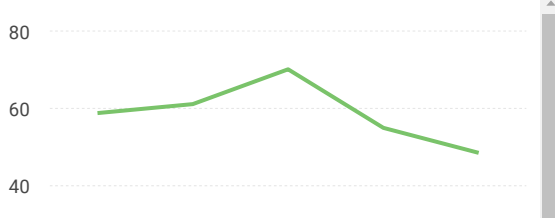

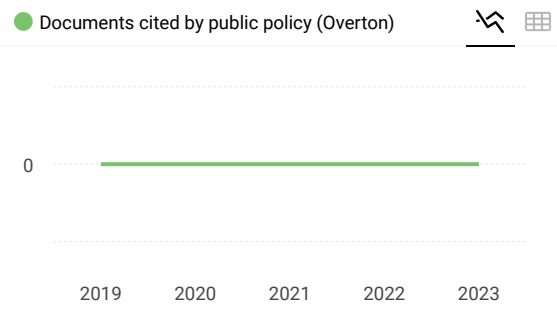

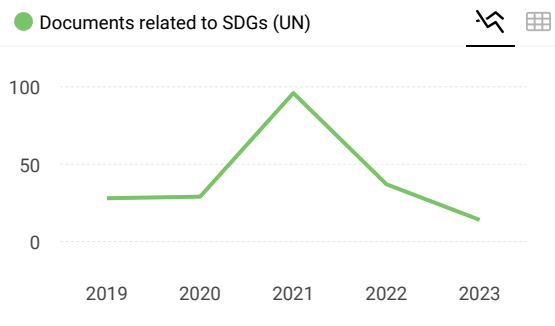

**Romanian Journal of Medical Practice**

Q4  
Medicine (miscellaneous)  
best quartile

SJR 2023  
0.11

powered by scimagojr.com

← Show this widget in your own website

Just copy the code below and paste within your html code:

`<a href="https://www.scimaç`

**SCImago Graphica**

Explore, visually communicate and make sense of data with our **new data visualization tool**.

Metrics based on Scopus® data as of March 2024

**Leave a comment**

Name

Email

(will not be published)



reCAPTCHA

Could not connect to the reCAPTCHA service.

Please check your internet connection and reload to get a reCAPTCHA challenge.

Privacy - Terms

Submit

The users of Scimago Journal & Country Rank have the possibility to dialogue through comments linked to a specific journal. The purpose is to have a forum in which general doubts about the processes of publication in the journal, experiences and other issues derived from the publication of papers are resolved. For topics on particular articles, maintain the dialogue through the usual channels with your editor.

Developed by:



Powered by:



Follow us on @ScimagoJR

Scimago Lab, Copyright 2007-2024. Data Source: Scopus®

EST MODUS IN REBUS

Horatio (Satire 1,1,106)

[Legal Notice](#)[Privacy Policy](#)